

Close Window

Control/Tracking Number: 09-A-6977-ARVO Activity: Abstract Current Date/Time: 12/9/2008 3:57:45 PM

An In-painting Method For Combining Multiple SD-OCT Scans With Applications To Z-motion Recovery, Noise Reduction and Longitudinal Studies.

Author Block: *D.A. Tolliver*¹, *H. Ishikawa*^{2,3}, *J.S. Schuman*^{2,3}, *G.L. Miller*¹. ¹Computer Science, Carnegie Mellon University, Pittsburgh, PA; ²Sch Md/Eye Ctr, Ophth & Vis Sci Ctr/Eye & Ear Inst, Univ of Pittsburgh, Pittsburgh, PA; ³Bioengineering, Swanson School of Engineering, Univ. of Pittsburgh, Pittsburgh, PA.

Abstract: Purpose:

Eye motion during scan aquisition of SD-OCT volumes produces motion artifacts, and missing or poorly sampled regions, that ultimately hinder diagnosis and interfere with registration of multiple scans in longitudinal studies. We propose a method of combining multiple scans to produce a single rectified volume. The method can also be used to recover z-motion and remove in scans, as well as produce residual images and volumes for use in longitudinal analysis of disease progression.

Methods:

Single 3D SD-OCT (Cirrus HD-OCT; Carl Zeiss Meditec, Inc., Dublin, CA) scans and orthogonal raster 3D SD-OCT (Bioptigen SDOCT; Bioptigen, Inc., Research Triangle Park, NC) scan pairs were included in the study. Both scan types were used in computing the distributions over scleral and non-scleral shape. Given two scans, with orthogonal raster acquisition patterns, an optimization method motived by texture in-painting was used to select and stitch together a locally optimal collection of b-scan patches into a 3D volume. In the process, the relative z-motion of the eye in each scan is recovered. Figure 1 shows a transversal raster scan before and after rectification, the A-scan samples sites are linear in the left and automatically determined on the right.

Results:

Statistical shape models (based on PCA) were estimated of both scleral shape, over samples of annotated B-scans, and non-scleral shape over annotated transversal scans, derived from 3D-OCT scans of healthy subjects. The assessment measured the scleral shape along transversal images (across B-scans), see figure. In the perfect overlap area (figure, green box, a 63% area in scan pairs) 94.1% of the corrected transversal scans were more likely to have been sampled from the scleral shape distribution than the non-scleral shape distribution (at 98% confidence). 1.63 A-scans were used to estimate A-scan intensities in the combined volume, reducing visual noise.

Conclusions:

This automatic method produces a single combined scan with low residual z-motion and improved noise characteristics.

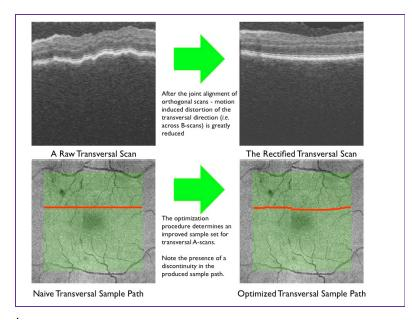

Author Disclosure Information: D.A. Tolliver, None; H. Ishikawa, Bioptigen, P; J.S. Schuman, Bioptigen, P; Carl Zeiss Meditec, Inc., P; Alcon, R; Allergan, R; Carl Zeiss Meditec, Inc., R; Heidelberg Engineering, R; Merck, R; Lumenis, R; Optovue, R; Pfizer, R; G.L. Miller, None.

Reviewing Codes (Complete): 279 multidisciplinary ophthalmic imaging (Poster Only) - MOI

Presentation Preference (Complete): & nbspPoster Only

Keyword (Complete): 549 image processing ; 552 imaging/image analysis: non-clinical ; 685 retina

Clinical Trial and Newsworthy (Complete):

*Does the study meet the definition of a clinical trial?: No *Newsworthy: No

Support (Complete): *Support : UPMC Grant, NSF Grant

Status: Complete

Powered by <u>OASIS</u>, The Online Abstract Submission and Invitation System SM © 1996 - 2008 <u>Coe-Truman Technologies. Inc.</u> All rights reserved.